Boney Landmark Review Guide

Axial Skeleton

- A. Mastoid Process
- B. Occipital Ridge
- C. C2 - C7
- D. T1-T12
- E. L1-L5
- F. Sacrum
- G. Coxyxx
- H. PSIS
- I. ASIS
- J. Pubic Symphysis
- K. Ishial Tuberosity
- L. Floating Ribs
- M. Manubrium of the Sternum
- N. Xyphoid Process
- O. Illiac Crest



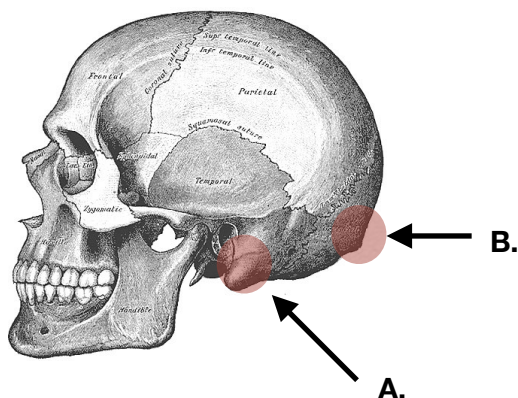

Apendicular Skeleton

Upper Body

- 1. Medial border of the scapula
- 2. Lateral border of the scapula
- 3. Inferior angle of the scapula
- 4. Superior angle of the scapula
- 5. Acromion of the scapula
- 6. Coracoid Process of the scapula
- 7. Medial Epicondyle of the humerus
- 8. Lateral Epicondyle of the humerus

Lower Body

- 9. Greater Trochanter of the femur
- 10. Lesser Trochanter of the femur
- 11. Medial Epicondyle of the femur
- 12. Lateral Epicondyle of the femur
- 13. Shaft of the Tibia
- 14. Head of the Fibula
- 15. Medial Malleolus
- 16. Lateral Malleolus

